# Persistent Leg Drainage in a Pediatric Trauma Patient

Ashley Howard, DO, \* Michelle R. Rychalsky, PharmD, † and Thomas S. Murray, MD, PhD\*

# CASE

A 7-year-old male with a past medical history of asthma sustained multiple injuries in a motor vehicle accident including a left hip dislocation, left femur fracture, left radial fracture, a comminuted fracture of the lateral wall of the right orbit, a right retrobulbar hemorrhage and a non-displaced fracture of the posterior wall of the right maxillary sinus. He underwent closed reduction of the left hip dislocation, external fixation of the left femur fracture and closed reduction and casting of the left radial fracture with removal of the external fixator and submuscular plating of the left femur 7 days later. He was initially lost to follow-up until a visiting nurse, caring for his mother, noted that his left femur wound was draining. At his orthopedic visit 4 months after his accident, his physical examination was significant for a purulent collection at one of his incisions on the left lateral thigh (Fig. 1A). The rest of his physical examination was normal, and he was admitted to the hospital for further workup. The purulent collection was aspirated and was ultimately culture negative. A radiograph of the left femur showed exuberant callus at the fracture

sites. His vital signs included a temperature of 36.9 °C, pulse of 118 beats/min, blood pressure of 105/47 mm Hg, respiratory rate of 20 breaths/min and oxygen saturation of 100% in ambient air. His laboratory studies on admission were: white blood cell count of  $14.9 \times 1000/\mu$ L (reference range 4.0–15.0  $\times$  1000/µL) with 69.9% neutrophils (reference range 26.0%-77.0%), 17.3% lymphocytes (reference range 12.0%-60.0%), 8.9% monocytes (reference range 3.0%-14.0%), 3% eosinophils (reference range 0.0%-10.0%), 0.2% basophils (reference range 0.0%-4.0%) and 0.7% immature granulocytes (reference range 0.0%-3.0%), high sensitivity C-reactive protein (CRP) of 39 mg/L (reference range <1.0 mg/L) and an erythrocyte sedimentation rate (ESR) of 78 mm/h (reference range 0-20 mm/h). He was taken to the operating room (OR) the following day where 2 areas of pus within the most distal incision and a sinus tract tracking behind the femur and onto the previously placed metal plate were identified. The area was washed out, the hardware was removed, and he was started empirically on oxacillin. Aerobic and Anaerobic bacterial cultures were negative except for 2 different isolates of coagulase-negative

staphylococcus that were not recovered from plates but grew only from the thioglycolate broth after 4 days suggesting low levels of bacteria. He was switched from oxacillin to vancomycin 15 mg/kg/dose every 8 hours, resulting in an initial trough level of 6.8 µg/mL. When his spica cast was removed 5 days postoperatively, a new superficial purulent collection in the middle left lateral femur was noted that required another washout. He was continued on vancomycin, which had been adjusted to 15 mg/kg/dose every 6 hours, to maintain troughs between 15 and 20 µg/mL, with a maximum trough level of 19.6 µg/mL. Twenty-two days later, the sutures were removed, and again purulent drainage was found at the lower and mid incision sites of the left lateral thigh. Magnetic resonance imaging (MRI) showed several thin tracts extending from the femur to the skin in addition to diffuse areas of bone marrow, adjacent soft tissue, and muscular edema as well as chronic periosteal reaction (Fig. 1B). Interestingly, his inflammatory markers had all decreased (CRP 5.3 mg/L, ESR 25 mm/h, and WBC  $8.4 \times 1000/\mu$ L). Cultures taken during the third incision and drainage in the OR revealed the diagnosis.

For Denouement see P. 598.

Accepted for publication October 25, 2020

From the \*Section Pediatric Infectious Diseases and Global Health, Department of Pediatrics, Yale School of Medicine, New Haven, Connecticut; †Department of Pharmacy Services, Yale-New Haven Hospital, New Haven, Connecticut.

- The authors have no funding or conflicts of interest to disclose.
- Address for correspondence: Ashley Howard, DO, Section Pediatric Infectious Diseases and Global Health, Department of Pediatrics, Yale School of Medicine, YCHRC 464 Congress Ave Room Number 210B, Second Floor, New Haven, CT 06519. E-mail: ashley.howard@yale.edu

Copyright © 2020 Wolters Kluwer Health, Inc. All rights reserved.

ISSN: 0891-3668/21/4006-0597

DOI: 10.1097/INF.000000000003004

The Pediatric Infectious Disease Journal • Volume 40, Number 6, June 2021

## DENOUEMENT

(Pediatr Infect Dis J 2021;40:598–599)

### Continued from P. 597.

One hundred fifty-two days following the initial traumatic MVA, the patient was taken for a third incision and drainage where pus was found at the original incision sites and under the iliotibial band and portions of the vastus lateralis that required debridement. Several bone biopsies and cultures of purulent fluid from the bone were collected for staining and culture. Stains were negative for bacterial, fungal, and acid-fast bacilli organisms. One of 3 cultures of the pus grew 3 colony-forming units of Clostridioides difficile after anaerobic incubation for 3 days. This was identified by matrix-assisted laser desorption/ ionization-time of flight mass spectrometry using the Vitek mass spectrometry (bioMérieux) in vitro diagnostic database. Bacterial, fungal and acid-fast bacilli cultures of the bone remained sterile, and a molecular test for non-tuberculosis mycobacteria was negative. Bone biopsies from the distal and mid-left femur showed chronic osteomyelitis. Repeat MRI 7 days later, revealed an increased non-enhancing region within the distal femoral marrow concerning for necrotic versus purulent material, which communicated with a fluid-enhancing tract toward the skin and a sequestered cortical bone fragment in the mid to distal femur. Despite continued treatment with IV vancomycin, his inflammatory markers increased: WBC 10.9  $\times$  1000/µL, CRP 42.8 mg/L and ESR 59 mm/h. Back in the OR, a sinus tract in the distal aspect of the superior incision was debrided, and pus was noted to be tracking down to a subperiosteal abscess. Empiric metronidazole was started due to the previous positive culture for C. difficile, and vancomycin was continued. Three of 4 tissue cultures grew C. difficile, after anaerobic incubation. Vancomycin was discontinued following lack of improvement after 6 weeks of therapy. A follow-up MRI of the left femur 21 days following the last OR intervention re-demonstrated chronic osteomyelitis with persistent draining fistulous tracts but without progression or new findings. His inflammatory markers were: WBC 6.2  $\times$  1000/µL, CRP 0.3 mg/L and ESR 8 mm/h. He completed 3 weeks of IV metronidazole therapy and was transitioned to oral therapy 188 days following the initial injury. He remains on oral metronidazole for chronic osteomyelitis. At his last follow-up visit, his physical examination was significant for no further purulent drainage from the lateral thigh incisions. He continued to have a mildly elevated ESR of 25 mm/h, but a normal CRP of 0.3 mg/L. He is planned

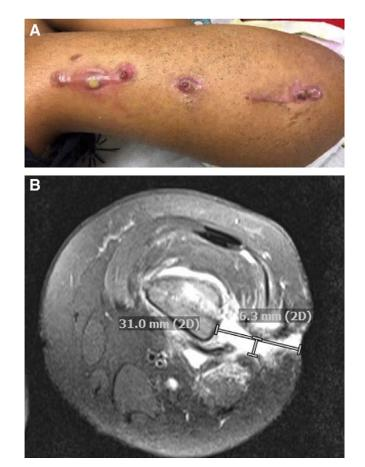

**FIGURE 1**. *Clostridium difficile* osteomyelitis. A: Four months after being the victim of a motor vehicle accident, the patient's clinical examination was significant for 3 incisions along the left lateral thigh with a purulent collection noted at the lower incision. B: MRI 5 months following initial motor vehicle accident was significant for several thin tracts extending from the femur to the skin in addition to diffuse areas of bone marrow, adjacent soft tissue, and muscular edema as well as chronic periosteal reaction. <u>full color</u>

to undergo sequestrum removal with leglengthening.

Extra-intestinal C. difficile infection is an uncommon manifestation of a common hospital-acquired organism.1-2 There are 5 case series describing extraintestinal C. difficile infection since 1962, and 1 report following a fecal microbiota transplant.<sup>2-8</sup> Two of these case series conducted by Mattila et al<sup>3</sup> and Gupta et al<sup>4</sup> over 10-year periods identified that extraintestinal C. difficile infection represented 0.17% and 0.61%, respectively, of all C. difficile infections. These case series included patients with bacteremia, abdominopelvic infections most commonly following a disruption to the colonic wall, postoperative infections, wound infections, osteomyelitis, prosthetic joint infections, splenic abscesses, a brain abscess, pulmonary infection, and isolation of the organism from pericardial fluid.<sup>2-7,9</sup>

Thirteen previous cases of C. difficile bone and joint infections have been reported, including 6 children.<sup>2-4,7</sup> Bone and joint infections were associated with hardware, trauma, or underlying conditions of malignancy or hemoglobinopathy. Six of the 10 case reports included orthopedic hardware.<sup>2</sup> It is possible that these may have occurred through bacteremia with bacterial seeding; however, it is also possible that surgical incisions were contaminated by stool. Most commonly, C. difficile was isolated from polymicrobial cultures; however, some patients did have pure culture growth of *C. difficile*.<sup>2–5,7</sup> Our patient's initial aerobic and anaerobic cultures were negative with growth of coagulase-negative staphylococcus from the thioglycolate broth, suggesting a low number of bacteria; however, 2 further separate sets of aerobic and anaerobic surgical cultures yielded only positive anaerobic cultures for C. difficile. C. difficile has been

598 | www.pidj.com

© 2020 Wolters Kluwer Health, Inc. All rights reserved.

reported in trauma patients who were previously healthy, and developed deep wound infections, fasciitis, and gas gangrene, supporting that *C. difficile* can be an aggressive pathogen in wound infections.<sup>3</sup>

Review of extraintestinal *C. difficile* cases show that a common feature is hospitalization and receipt of antibiotics, known risk factors for *C. difficile* colonization.<sup>3–5</sup> Most patients did not have clinical symptoms of diarrhea, but all had comorbidities such as previous surgeries, as this patient did.<sup>3–5,7</sup> Almost all patients received a regimen that included metronidazole in combination with vancomycin or another antibiotic.<sup>2,4,5</sup> Of note, our patient was initially started on vancomycin but required multiple surgical debridements and initiation of IV metronidazole before clinical improvement was observed.

C. difficile strains harboring the toxin B gene and ribotype 027 are considered hypervirulent and have been associated with vancomycin resistance.10,11 Given the lack of clinical improvement despite vancomycin trough levels between 15 and 20 µg/mL for 4 weeks, polymerase-chainreaction ribotyping and toxinotyping were performed on this isolate. The toxin B gene was not detected. The minimum inhibitory concentration was 0.25 µg/mL for metronidazole but not performed for vancomycin. Although it is unclear why this patient did not respond to vancomycin, one possibility is that vancomycin poorly concentrates in bone, with mean bone-to-serum concentration ratios ranging between 0.05 and 0.67.12 Lower concentrations are achieved in the setting of subtherapeutic trough levels, presence of avascular tissue at or around

the site of osteomyelitis, and ischemia, which was likely sustained in the setting of initial trauma in this case. Most studies that evaluated vancomycin bone-to-serum concentration ratios assessed sternal bone, rather than long bones in which vancomycin is likely to achieve lower concentrations. Vancomycin achieves cancellous and cortical bone concentrations of 3.8 and 4.5  $\mu$ g/ mL, respectively, lower than comparative metronidazole concentrations of 5.6 and 5.7 µg/mL.12 Studies comparing efficacy of vancomycin and metronidazole for treatment of C. difficile osteomyelitis have not been performed. Additionally, mechanisms of resistance to these antimicrobials, specifically in the setting of biofilm production and tissue ischemia, are neither fully understood nor comprehensively described in the literature. The ability to achieve higher metronidazole concentrations in long bone may explain why the addition of metronidazole has been required for resolution of infection in reported cases of C. difficile osteomyelitis. As C. difficile is not commonly recovered from extra-intestinal infections, its role as a pathogen when identified in cultures from these sites requires careful consideration. In the appropriate clinical setting empiric treatment with metronidazole should be considered, especially if it is recovered from a chronic infection that has failed traditional empiric therapy.

#### REFERENCES

 McDonald LC, Gerding DN, Johnson S, et al. Clinical practice guidelines for *Clostridium difficile* infection in adults and children: 2017 update by the Infectious Diseases Society of America (IDSA) and Society for Healthcare Epidemiology of America (SHEA). *Clin Infect Dis.* 2018;66:e1–e48.

- Al-Najjar A, Al-Rawahi GN, Hoang LM, et al. *Clostridium difficile* vertebral osteomyelitis. *Pediatr Infect Dis J.* 2013;32:1030–1032.
- Mattila E, Arkkila P, Mattila PS, et al. Extraintestinal *Clostridium difficile* infections. *Clin Infect Dis.* 2013;57:e148–e153.
- Gupta A, Patel R, Baddour LM, et al. Extraintestinal *Clostridium difficile* infections: a single-center experience. *Mayo Clin Proc.* 2014;89:1525–1536.
- Wolf LE, Gorbach SL, Granowitz EV. Extraintestinal *Clostridium difficile*: 10 years' experience at a tertiary-care hospital. *Mayo Clin Proc.* 1998;73:943–947.
- Byl B, Jacobs F, Struelens MJ, et al. Extraintestinal *Clostridium difficile* infections. *Clin Infect Dis.* 1996;22:712.
- García-Lechuz JM, Hernangómez S, Juan RS, et al. Extra-intestinal infections caused by *Clostridium difficile. Clin Microbiol Infect.* 2001;7:453–457.
- Gardiner BJ, Thorpe CM, Pinkham NV, et al. A repeat offender: recurrent extraintestinal *Clostridium difficile* infection following fecal microbiota transplantation. *Anaerobe*. 2018;51:68–72.
- Mohamed A, Sostre V, Patel H, et al. *Clostridium difficile* causing empyema. *Case Rep Gastroenterol.* 2018;12:633–639.
- Song PH, Min JH, Kim YS, et al. Rapid and accurate diagnosis of *Clostridium difficile* infection by real-time polymerase chain reaction. *Intest Res.* 2018;16:109–115.
- Peng Z, Jin D, Kim HB, et al. Update on antimicrobial resistance in *Clostridium difficile*: resistance mechanisms and antimicrobial susceptibility testing. *J Clin Microbiol*. 2017;55:1998–2008.
- Landersdorfer CB, Bulitta JB, Kinzig M, et al. Penetration of antibacterials into bone: pharmacokinetic, pharmacodynamic and bioanalytical considerations. *Clin Pharmacokinet*. 2009;48:89–124.